



MLA AKT Practice Paper Exam Part 2

The MLA AKT Exam Board has put together a 200-item practice exam (2 x 100 item papers) to help medical students prepare for the UK Medical Licensing Assessment Applied Knowledge Test (MLA AKT). Blueprinted to the GMC Content Map this exam has been designed to reflect the style and type of question that students will encounter.

The practice exam comes with and without the answer options.

We hope students will find this a valuable resource.

Should you have any questions about the clinical content of the practice exam please speak to the Assessment Lead in your school in the first instance.

Any redistribution or reproduction of part or all of the contents in any form is prohibited other than for personal, educational and non-commercial use.



1. A 64 year old woman with an ileus had an elective hemicolectomy 1 day ago. She has a history of polymyalgia rheumatica. She has taken prednisolone (10 mg once daily) for the past 6 months.

Which is the most appropriate management of her corticosteroid therapy?

- A. Oral dexamethasone
- B. Oral prednisolone at double normal dose
- C. Oral prednisolone at normal dose
- D. Parenteral hydrocortisone
- E. Parenteral methylprednisolone



- 2.** A 70 year old man has unintentional weight loss for 3 months. He has a palpable, non-tender gallbladder.

Investigations:

CT scan of thorax, abdomen and pelvis shows a 3.5 cm mass in the head of the pancreas causing biliary duct dilation but no evidence of distant metastases or vascular invasion

What is the most appropriate next step in management?

- A.** Endoscopic stenting of the common bile duct with palliative chemotherapy
- B.** Neoadjuvant chemoradiotherapy followed by surgery
- C.** Pancreatic enzyme replacement and nutritional support
- D.** Surgical resection with pancreaticoduodenectomy (Whipple procedure)
- E.** Total pancreatectomy with splenectomy



- 3.** A 69 year old man has recently returned to the ward following an emergency Hartmann's procedure for large bowel obstruction and develops rapidly increasing abdominal pain and distension. There is an abdominal tube drain with 300 mL of blood in the bag. His epidural is in situ (block recorded as T6 both sides in recovery). His temperature is 37.4°C, pulse rate 120 bpm, BP 90/65 mmHg, respiratory rate 35 breaths per minute and oxygen saturation 98% on 40% oxygen.

Senior help has been requested.

Which is the most appropriate next step in management?

- A.** 2 units of O negative blood
- B.** Call the acute pain team
- C.** CT scan of abdomen
- D.** IV 500 mL of 0.9% sodium chloride
- E.** IV morphine



4. An 80 year old woman is reviewed in the renal clinic. Over the past 2 years, she has developed non-tender, hard nodules on her hands and elbows that can exude chalky material. She has CKD stage 4 and type 2 diabetes mellitus. She had an episode of gout 5 years ago. She is taking lisinopril, insulin, atorvastatin, alfacalcidol and aspirin.

Investigations:

Creatinine 190 $\mu\text{mol/L}$ (60–120)

Calcium 2.3 mmol/L (2.2–2.6)

Phosphate 1.6 mmol/L (0.8–1.5)

eGFR 23 mL/min/1.73 m^2 (>60)

Urate 0.52 mmol/L (0.14–0.34)

She is due to start allopurinol.

Which is the most appropriate additional treatment to prescribe?

- A. Calcium acetate
- B. Colchicine
- C. Indometacin
- D. Prednisolone
- E. Probenecid



- 5.** A 74 year old man is admitted to the hospice with confusion and drowsiness of rapid onset. He has treatment-resistant metastatic lung cancer. He is very thirsty. He has no focal neurological signs, and no signs or symptoms of an acute infection. His wish is to be treated for reversible complications of the disease.

His capillary blood glucose is 5.2 mmol/L.

Investigations:

Blood results: awaited

Urinalysis: normal

Which is the most appropriate first treatment?

- A.** Intramuscular glucagon
- B.** Intravenous 0.9% sodium chloride infusion
- C.** Oral dexamethasone
- D.** Subcutaneous haloperidol
- E.** Subcutaneous midazolam infusion



- 6.** A 40 year old woman with multiple sclerosis develops acute retention of urine. Her bladder is catheterised. Four minutes later she becomes short of breath and lightheaded.

Her temperature is 37.4°C, pulse rate 126 bpm, BP 92/40 mmHg, respiratory rate 16 breaths per minute and oxygen saturation 93% breathing air. She is sweaty and agitated. Her breathing is laboured and she has an expiratory wheeze.

Which is the most likely diagnosis?

- A.** Anaphylaxis
- B.** Autonomic dysreflexia
- C.** Bladder perforation
- D.** Urinary sepsis
- E.** Vasovagal syncope



- 7.** A 24 year old white woman is referred to the rheumatology clinic because her fingers have been changing colour in the cold for the past year. She also has recurrent mouth ulcers and pain in the small joints of her hands.

She has an erythematous rash across her nose and cheeks.

Which is the most appropriate antibody test to confirm the diagnosis?

- A.** Anticardiolipin
- B.** Anti-cyclic citrullinated protein
- C.** Anti-double stranded DNA
- D.** Anti-neutrophil cytoplasmic
- E.** Anti-smooth muscle



- 8.** A 54 year old woman has surgery for a T2 N1 M0 left-sided breast cancer. Histology shows an invasive ductal cancer that is oestrogen receptor negative and HER-2 receptor positive. It is planned that she will have postoperative chemotherapy.

What additional treatment is the multidisciplinary team most likely to recommend?

- A.** Bevacizumab
- B.** Cetuximab
- C.** Ipilimumab
- D.** Rituximab
- E.** Trastuzumab



- 9.** A 54 year old woman has a hemicolectomy. After the procedure, a nurse runs through the 'sign out' element of the WHO surgical safety checklist. She asks, 'Have all intravenous lines been flushed?'

Why is this question asked?

- A.** To draw attention to postoperative fluid prescribing
- B.** To ensure that the patient will be well hydrated
- C.** To involve the anaesthetist in the 'sign out' in addition to the surgeon
- D.** To prevent the later injection of residual anaesthetic drugs
- E.** To show that the intravenous cannula is patent



- 10.** A 78 year old man attends for a pre-operative assessment prior to an elective hernia repair. He has ischaemic heart disease and atrial fibrillation. He takes apixaban, aspirin, lisinopril, omeprazole and simvastatin.

Which medication should he be advised to stop prior to the procedure?

- A.** Apixaban
- B.** Aspirin
- C.** Lisinopril
- D.** Omeprazole
- E.** Simvastatin



- 11.** A 50 year old woman has her first screening mammogram, which shows a small area of microcalcification in the upper outer quadrant of her right breast. Histology from a core biopsy shows ductal carcinoma in situ. She has no risk factors for breast cancer.

Which is the most appropriate management?

- A.** No treatment now, rebiopsy in 6 months
- B.** Radiotherapy
- C.** Tamoxifen
- D.** Total mastectomy
- E.** Wide local excision of the lesion



- 12.** A 24 year old man has had palpitations for 1 hour. He has no chest pain or breathlessness. His temperature is 36.2°C, pulse rate 160 bpm, BP 110/65 mmHg, respiratory rate 20 breaths per minute and oxygen saturation 94% breathing air.

Investigations:
ECG (see image)

Vagal manoeuvres have no effect on his heart rate.



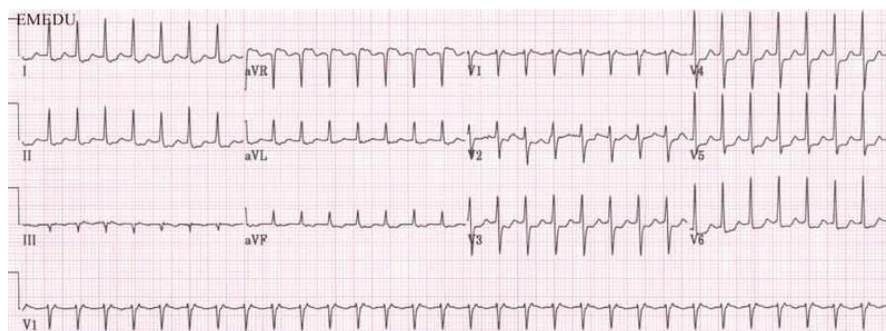

3196.2892

Which is the most appropriate initial treatment?

- A.** Adenosine
- B.** Amiodarone hydrochloride
- C.** Atropine sulfate
- D.** Digoxin
- E.** Metoprolol



- 13.** A 74 year old woman has 5 days of vomiting and diarrhoea, associated with progressive generalised weakness and fatigue.

Her temperature is 37.1°C, pulse 92 bpm, BP 108/68 mmHg, respiratory rate 16 breaths per minute and oxygen saturation 98% breathing air.

Investigations:

Sodium 148 mmol/L (135–146)

Potassium 2.6 mmol/L (3.5–5.3)

Urea 9.5 mmol/L (2.5–7.8)

Creatinine 89 µmol/L (60–120)

ECG: sinus rhythm with prominent U waves

What is the most appropriate treatment?

- A.** IV potassium chloride in 0.9% sodium chloride
- B.** IV potassium chloride in 5% glucose
- C.** IV sodium lactate (Hartmann's solution)
- D.** Oral potassium chloride with potassium bicarbonate
- E.** Oral rehydration solution



- 14.** A 20 year old man has a reduced conscious level and is not responding to questions. He was involved in a head-on road traffic collision and on arrival at hospital he was talking to the paramedics.

His pulse rate is 110 bpm, BP 105/70 mmHg and oxygen saturation 89% on 6 L/min oxygen. On painful stimulus, he groans and localises to pain but does not open his eyes. His pupils are 4 mm in diameter and reactive to light. There are no signs of facial trauma.

Which is the most appropriate airway intervention?

- A.** Cuffed tracheal tube
- B.** Laryngeal mask airway
- C.** Nasopharyngeal airway
- D.** Oropharyngeal airway
- E.** Tracheostomy

Correct Answer(s): A

Justification for correct answer(s): This is because the patient is comatose and unable to protect his airway. The first principle of resuscitation is Airway and oxygenation. (His GCS is 8)



- 15.** A 61 year old man attends the medical admissions unit with 2 days of confusion. Whilst there, he has a tonic–clonic seizure that is treated with lorazepam.

His temperature is 38.2°C.

Investigations:

Random plasma glucose 5.4 mmol/L

CT scan of head: low density area in the left medial temporal lobe

Cerebrospinal fluid:

Total protein 0.62 g/L (0.15–0.45)

Glucose 2.3 mmol/L (2.2–4.4)

Cell count 22 / μ L (<5)

Lymphocyte count 90% (60–70)

Gram stain negative

Which is the most appropriate management?

- A.** Intravenous aciclovir
- B.** Intravenous amphotericin B
- C.** Intravenous ceftriaxone
- D.** Oral amoxicillin
- E.** Oral ganciclovir

Correct Answer(s): A

Justification for correct answer(s): Confusion and seizure in a previously well adult with focal findings on CT in temporal lobe. CSF more suggestive of viral encephalitis than bacterial infection.



16. A 58 year old man has gradual bilateral hearing loss for 2 years. He has no systemic symptoms.

Both external auditory canals are normal and both eardrums have a light reflex with normal appearances. Weber's test is heard equally in both ears and Rinne's test in both ears is positive.

Which is the most likely diagnosis?

- A.** Cholesteatoma
- B.** Conductive deafness
- C.** Labyrinthitis
- D.** Meniere's disease
- E.** Presbycusis

Correct Answer(s): E

Justification for correct answer(s): This is a classical picture of presbycusis. Conductive deafness would have Weber's test towards the affected side and Rinne's test would be negative on the affected side. Usually there would be examination findings on otoscopy. Meniere's disease would have a history of systemic features: Cholesteatoma would have abnormal examination findings of the tympanum on the affected side and conductive hearing loss. Labyrinthitis has systemic features such as vertigo.



- 17.** A 54 year old woman has episodes of dizziness for 3 months. She feels that her surroundings spin around her and that she will fall. Moving her head or turning in bed often triggers her symptoms. She sometimes feels sick during attacks. She has nystagmus on sudden head movement. Her hearing is normal.

Which is the most likely diagnosis?

- A.** Benign paroxysmal positional vertigo
- B.** Cerebello-pontine angle tumour
- C.** Ménière's disease
- D.** Vertebrobasilar insufficiency
- E.** Viral labyrinthitis

Correct Answer(s): A

Justification for correct answer(s): BPPV causes these symptoms without hearing impairment, is episodic and typically triggered by head movement. Vertebrobasilar insufficiency is usually accompanied by other neurological symptoms but not nausea. Meniere's includes hearing deficit, viral labyrinthitis is usually short-lived, a tumour would not be expected to cause episodic symptoms dependent on head movement.



- 18.** A 31 year old man has 10 days of progressive fatigue and a productive cough with haemoptysis. He has gum bleeding, and a purpuric rash on his shins. He has no lymphadenopathy or hepatosplenomegaly.

Investigations:

Haemoglobin 72 g/L (130–175)

White cell count $70.0 \times 10^9/L$ (3.8–10.0)

Platelets $8 \times 10^9/L$ (150–400)

Blood film thrombocytopenia, neutropenia, large numbers of circulating blasts

Which is the most likely diagnosis?

- A.** Acute myeloid leukaemia
- B.** Aplastic anaemia
- C.** Chronic lymphocytic leukaemia
- D.** Chronic myeloid leukaemia
- E.** Hodgkin's lymphoma

Correct Answer(s): A

Justification for correct answer(s): High number of circulating blasts suggests AML, and patient also has anaemia, high WCC and low platelets which are also common findings in AML.



- 19.** A 41 year old man has had 4 weeks of sneezing, nasal discharge, itchy eyes and inflamed nasal mucosa. He has a history of severe eczema and asthma.

Investigations:

Haemoglobin 146 g/L (130–175)

White cell count $13.6 \times 10^9/L$ (4.0–11.0)

Platelets $204 \times 10^9/L$ (150–400)

Neutrophils $4.6 \times 10^9/L$ (2.0–7.5)

Eosinophils $6.8 \times 10^9/L$ (0–0.4)

Which is the most likely cause of his eosinophilia?

- A.** Atopy
- B.** Chronic myeloid leukaemia
- C.** Eosinophilic granulomatosis with polyangiitis
- D.** Lymphoma
- E.** Systemic mastocytosis

Correct Answer(s): A

Justification for correct answer(s): Eosinophilia is usually secondary and in this case the clinical picture suggests hay fever.



- 20.** A 65 year old woman is admitted having collapsed with loss of consciousness while shopping. She has a metallic aortic valve and takes warfarin.

She has a pulse rate 76 bpm, BP of 156/80 mmHg, respiratory rate 16 breaths per minute and oxygen saturation 96% on air. Her Glasgow coma score is 12 (eyes 3/4, verbal 4/5, motor 5/6). She has bruising around the right eye.

Investigations:

Prothrombin time 42 seconds (10–12)

International normalised ratio 3.3 (1.0)

Activated partial thromboplastin time 32 seconds (22–41)

Fibrinogen 3.4 g/dL (1.5–4.0)

CT scan of head: intracerebral haematoma in the left fronto-parietal region

She is given vitamin K intravenously.

Which is the next most appropriate additional treatment?

- A.** Intravenous mannitol
- B.** Intravenous prothrombin complex concentrate
- C.** Intravenous tranexamic acid
- D.** Oral nimodipine
- E.** Repeat intravenous vitamin K in 12 hours

Correct Answer(s): B

Justification for correct answer(s): BHS guidelines 2012.



21. A 63 year old man has had 6 months of right hip pain that is slowly worsening. He had systemic vasculitis diagnosed 12 months ago. He is taking prednisolone and mycophenolate mofetil.

Movement of the right hip is reduced in all directions.

Investigations:

Creatinine 140 $\mu\text{mol/L}$ (60–120)

CRP 8 mg/L (< 5)

X-ray of his hips and pelvis: (see image).



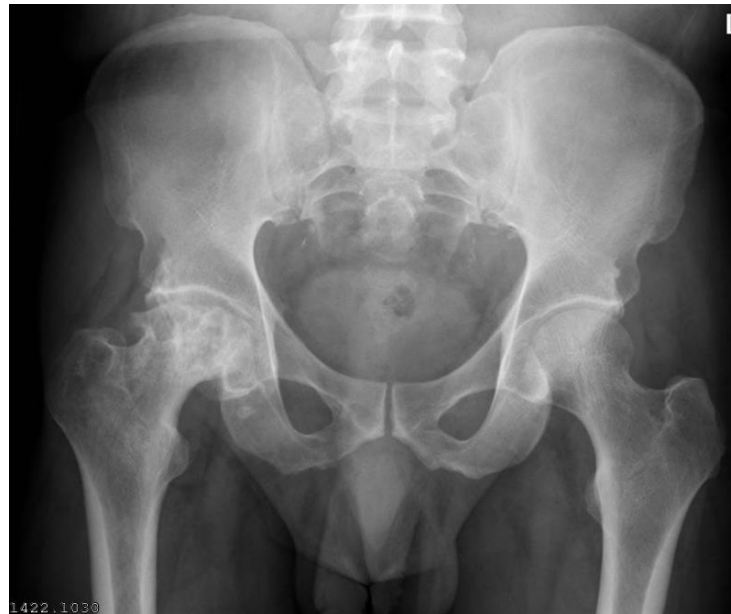

Which is the most likely diagnosis?

- A. Avascular necrosis
- B. Metastatic malignancy
- C. Renal osteodystrophy
- D. Subchondral fracture
- E. Tuberculosis

Correct Answer(s): A

Justification for correct answer(s): The patient has avascular necrosis secondary to corticosteroids. Perthes' disease would have a similar radiographic appearance but would only be seen in children.



- 22.** A 67 year old man with mesothelioma attends the oncology clinic 2 weeks after the insertion of a semi-permanent chest drain for recurrent pleural effusions. His breathing improved following the procedure. Over the past 10 days, he has had increasing discomfort over his right chest and neck.

His temperature is 36.5°C, pulse 80 bpm, BP 132/84 mmHg and oxygen saturation is 94% breathing air. He has crepitations over his neck and right side anterior chest wall.

A chest X-ray is obtained (see image).



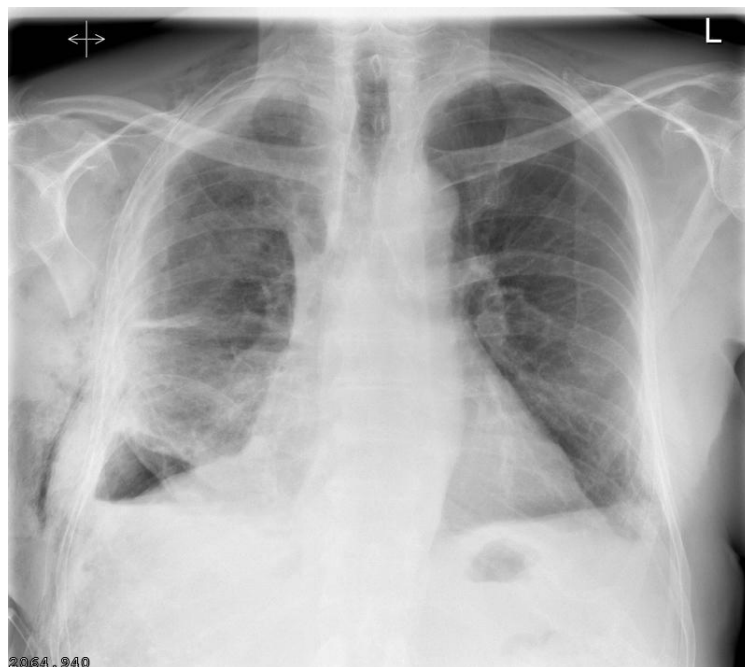

Which is the most likely cause of his chest and neck discomfort?

- A.** Empyema
- B.** Pneumonia
- C.** Pneumothorax
- D.** Progressive mesothelioma
- E.** Subcutaneous emphysema

Correct Answer(s): E

Justification for correct answer(s): Extensive surgical emphysema from cracked drain



- 23.** A 43 year old woman has a family history of breast and ovarian cancer, and is found to have a BRCA1 mutation. She reports no symptoms and she has no medical problems. Her lifetime risk of developing ovarian cancer is estimated to be 40%.

Which is the most appropriate strategy for prevention of ovarian cancer?

- A.** Bilateral salpingo-oophorectomy
- B.** MR imaging of pelvis every 2 years
- C.** Oral contraceptive pill
- D.** Serum CA125 every 4 months
- E.** Transvaginal ultrasonography every 4 months



- 24.** A 70 year old woman has worsening right upper quadrant pain. She has metastatic colorectal cancer and has lost 8 kg in weight in 3 months. Her performance status is 3.

Investigations:

Alkaline phosphatase (ALP) 400 IU/L (25–115)

Albumin 28 g/L (35–50)

Alanine aminotransferase (ALT) 350 IU/L (10–50)

Aspartate aminotransferase (AST) 453 IU/L (10–40)

Bilirubin (total) 48 μ mol/L (<21)

Gamma glutamyl transferase (γ GT) 882 IU/L (9–40)

CT scan of abdomen: multiple liver metastases

What is the most appropriate management?

- A.** Best supportive care
- B.** Hepatology referral
- C.** Palliative chemotherapy
- D.** Palliative radiotherapy
- E.** Urgent ERCP



- 25.** A 43 year old man has 2 days of diarrhoea, opening his bowels 10 times per day, but with no blood. He is being treated with immunotherapy (pembrolizumab) for metastatic malignant melanoma. His family are not unwell and he has no recent foreign travel.

His temperature is 37.1°C, pulse rate 110 bpm, BP 100/60 mmHg, respiratory rate 15 breaths per minute and oxygen saturation 98% breathing air. Examination reveals dehydration and a diffusely tender abdomen.

Which is the most likely diagnosis?

- A.** Bacterial colitis
- B.** Colonic metastases of melanoma
- C.** Immune-mediated colitis
- D.** Irritable bowel syndrome
- E.** Viral colitis



- 26.** A 65 year old woman has acute right thigh pain and inability to bear weight on the right leg following a fall. She has non-small cell lung cancer and is receiving chemotherapy.

She has tenderness and swelling in the right thigh, with deformity and bruising.

Investigations:

Alkaline phosphatase (ALP) 231 IU/L (25–115)

Calcium (adjusted) 2.7 mmol/L (2.2–2.6)

X-ray right femur: transverse midshaft femoral fracture with pathological changes suggestive of metastatic involvement

She is given analgesia.

Which is the most appropriate next step in management?

- A.** Femoral intramedullary nail
- B.** IV pamidronate disodium
- C.** Radiotherapy
- D.** Right hemiarthroplasty
- E.** SC denosumab



- 27.** A 25 year old woman is bruising easily and feels very tired over 3 weeks. She is struggling to concentrate in lectures and is sleeping poorly.

Investigations:

Haemoglobin 68 g/L (115–150)

White cell count $28 \times 10^9/L$ (4.0–11.0)

Platelets $80 \times 10^9/L$ (150–400)

Neutrophils $1.5 \times 10^9/L$ (2.0–7.5)

Lymphocytes $26 \times 10^9/L$ (1.1–3.3)

Blood film: blast cells with Auer rods

Which is the most likely diagnosis?

- A.** Acute lymphoblastic leukaemia
- B.** Acute myeloid leukaemia
- C.** Chronic lymphocytic leukaemia
- D.** Chronic myeloid leukaemia
- E.** Myelodysplasia



- 28.** A 23 year old woman now has acute pain after sustaining a twisting injury to her right knee during a game of hockey. She reports an episode of her knee locking in position.

She has a small effusion in the right knee, with medial joint line tenderness. She cannot fully straighten the knee.

Which is the most likely diagnosis?

- A.** Anterior cruciate ligament rupture
- B.** Lateral collateral ligament sprain
- C.** Lateral meniscus tear
- D.** Medial collateral ligament sprain
- E.** Medial meniscus tear



29. A 36 year old woman has had pain in her hand for 4 weeks. She is 35 weeks pregnant.

The pain radiates from her wrist to the index and middle fingers and is accompanied by numbness and tingling. Tinel's test is negative.

Which is the single most likely diagnosis?

- A.** Carpal tunnel syndrome
- B.** Lateral epicondylitis
- C.** Multiple sclerosis
- D.** Thoracic outlet syndrome
- E.** Ulnar nerve entrapment



30. A 52 year old woman has progressive swelling of her legs over the past 2 weeks. She has a history of disseminated renal cancer.

She has pitting oedema to her groins and dilated veins over her lower abdomen.

Which is the most likely cause of her leg swelling?

- A.** Hypoalbuminaemia
- B.** Inferior vena cava occlusion
- C.** Lymphatic obstruction
- D.** Portal vein occlusion
- E.** Right heart failure



- 31.** A 77 year old man with metastatic prostate cancer is receiving palliative care on the medical ward. He reports increasing abdominal discomfort and has not passed stool for 5 days. He is taking regular morphine MR and lactulose twice daily.

He appears tired and mildly dehydrated. His abdomen is distended, with generalised discomfort but no guarding. Digital rectal examination reveals firm faeces in the rectum.

What is the most appropriate initial management?

- A.** Add macrogol
- B.** Add senna
- C.** Insert a glycerol suppository
- D.** Request X-ray of abdomen
- E.** Switch lactulose to senna



- 32.** A 22 year old woman has lumps in both breasts for 3 months. They are sometimes painful, particularly before menstruation.

There are approximately nine small lumps in each breast, which are tender to palpation. The largest is 1 cm in diameter. There are no nipple changes, and she has no axillary lymphadenopathy.

Which is the most likely diagnosis?

- A.** Breast cancer
- B.** Duct ectasia
- C.** Fat necrosis
- D.** Fibroadenomas
- E.** Fibrocystic disease



- 33.** A 30 year old woman has 1 year of episodes when all her fingers become cold and blue, followed by redness and pain. The attacks have been worse in winter. Her symptoms have not responded to non-pharmacological interventions.

Examination of her hands is normal.

Investigations:

Antinuclear antibodies (ANA) positive 1:160

Which is the most appropriate treatment?

- A.** Aspirin
- B.** Hydroxychloroquine sulfate
- C.** Losartan potassium
- D.** Nifedipine
- E.** Sildenafil



34. A 37 year old woman had an open cholecystectomy 2 days ago. She has type 1 diabetes mellitus and usually takes insulin aspart (NovoRapid®) 1 unit per 10 grams of carbohydrate at each meal and insulin degludec (long-acting) 24 units subcutaneously before bed. Her insulin degludec has been continued alongside a variable rate intravenous Actrapid® insulin infusion, which is currently at 3 units per hour.

She is ready to start eating. She has just had 6 units of NovoRapid® insulin subcutaneously with breakfast.

How long after giving the subcutaneous NovoRapid® should the variable rate insulin infusion be stopped?

- A.** 30 minutes
- B.** 2 hours
- C.** 3 hours
- D.** 4 hours
- E.** Immediately



- 35.** A 47 year old man is brought to the emergency department after being found confused at home beside empty packets of amitriptyline.

His temperature is 36.8°C, pulse 128 bpm, BP 94/60 mmHg, respiratory rate 24 breaths per minute and oxygen saturation is 97% breathing air. He has dilated pupils and dry mucous membranes. His capillary blood glucose is 5.0 mmol/L.

Investigations:

ECG: sinus tachycardia with a QRS duration of 140 ms

What is the primary mechanism responsible for the cardiac abnormalities?

- A.** Blockade of fast sodium channels
- B.** Competitive antagonism at muscarinic acetylcholine receptors
- C.** Excess β -adrenergic receptor stimulation
- D.** Increased intracellular calcium release from the sarcoplasmic reticulum
- E.** Inhibition of potassium channels



36. A 28 year old man has rheumatoid arthritis. His renal and hepatic function are normal.

He is advised to take methotrexate.

Which additional drug should be prescribed to minimise adverse effects?

- A.** Alendronic acid
- B.** Ascorbic acid
- C.** Folic acid
- D.** Lansoprazole
- E.** Naproxen



37. A 28 year old woman attends the breast clinic. She is currently breast feeding her six week old baby.

Examination confirms a fluctuant tender area extending from the areolar complex to the superolateral quadrant of her right breast.

Which is the most likely causative organism?

- A.** *Candida albicans*
- B.** *Corynebacterium ulcerans*
- C.** Group B streptococcus
- D.** *Klebsiella pneumoniae*
- E.** *Staphylococcus aureus*



- 38.** A 6 year old boy has a runny nose and a sore throat for 2 days. He has a documented allergy to penicillin (causing anaphylaxis).

His temperature is 38.2°C, pulse rate 120 bpm (75–115), respiratory rate 30 breaths per minute (18-24) and oxygen saturation 98% breathing air.

His tonsils are enlarged and covered with white exudate.

Which is the most appropriate treatment?

- A.** Ciprofloxacin
- B.** Clarithromycin
- C.** Co-amoxiclav
- D.** Metronidazole
- E.** No antibiotic prescription



- 39.** An 80 year old woman is admitted to the surgical ward with suspected bowel obstruction. She has a history of treated heart failure, hypertension and atrial fibrillation.

Her temperature is 36.9°C, pulse rate 78 bpm and BP 148/84 mmHg. There is no peripheral oedema. She weighs 55 kg.

Investigations:

Sodium 142 mmol/L (135–146)

Potassium 4.2 mmol/L (3.5–5.3)

Urea 6.2 mmol/L (2.5–7.8)

Creatinine 78 µmol/L (60–120)

Following surgical review, she is to have nil by mouth.

Which is the most appropriate volume of IV fluid to prescribe over the next 24 h?

- A.** 1 L
- B.** 1.5 L
- C.** 2 L
- D.** 2.5 L
- E.** 3 L



- 40.** A 24 year old woman has taken a deliberate mixed overdose. She now has nausea, vomiting and ringing in her ears.

Investigations:

Sodium 144 mmol/L (135–146)

Potassium 4.1 mmol/L (3.5–5.3)

Chloride 102 mmol/L (95–106)

Arterial blood gas breathing air:

pH 7.25 (7.35–7.45)

PO₂ 15 kPa (11–15)

PCO₂ 3.4 kPa (4.6–6.4)

Bicarbonate 15 mmol/L (22–30)

Which medication is most likely to have caused these findings?

- A.** Amitriptyline hydrochloride
- B.** Aspirin
- C.** Codeine phosphate
- D.** Paracetamol
- E.** Sertraline



- 41.** A 43 year old woman has 4 months of recurrent episodes of sudden onset dizziness lasting from 20 minutes to several hours. These episodes occur approximately twice per month. Each episode is often preceded by a sensation of fullness in her right ear and accompanied by tinnitus.

On Rinne testing air conduction is better than bone conduction bilaterally and Weber test lateralises to the left.

What is the most likely finding on audiometry?

- A.** Bilateral high frequency sensorineural hearing loss
- B.** Left-sided conductive hearing loss
- C.** Left-sided high frequency sensorineural hearing loss
- D.** Right-sided conductive hearing loss
- E.** Right-sided low frequency sensorineural hearing loss



- 42.** A 57 year old man has 7 days of worsening numbness and tingling in his feet, now affecting his thighs. He has reduced sensation when wiping himself after defaecation. He had sciatica last year. He has type 2 diabetes mellitus and takes metformin. He was given the influenza vaccine 3 weeks ago.

His legs have normal tone and strength. Ankle reflexes are absent and plantar responses are flexor. There is bilaterally reduced pinprick sensation over his feet and the posterior calves and thighs.

What is the most likely diagnosis?

- A.** Cauda equina syndrome
- B.** Diabetic radiculopathy
- C.** Guillain–Barré syndrome
- D.** Post-vaccination transverse myelitis
- E.** Thoracic spinal cord compression



- 43.** An 80 year old woman slips on ice and falls on to her outstretched hand. She has a painful left wrist with deformity of her left forearm. An X-ray is taken (see image).



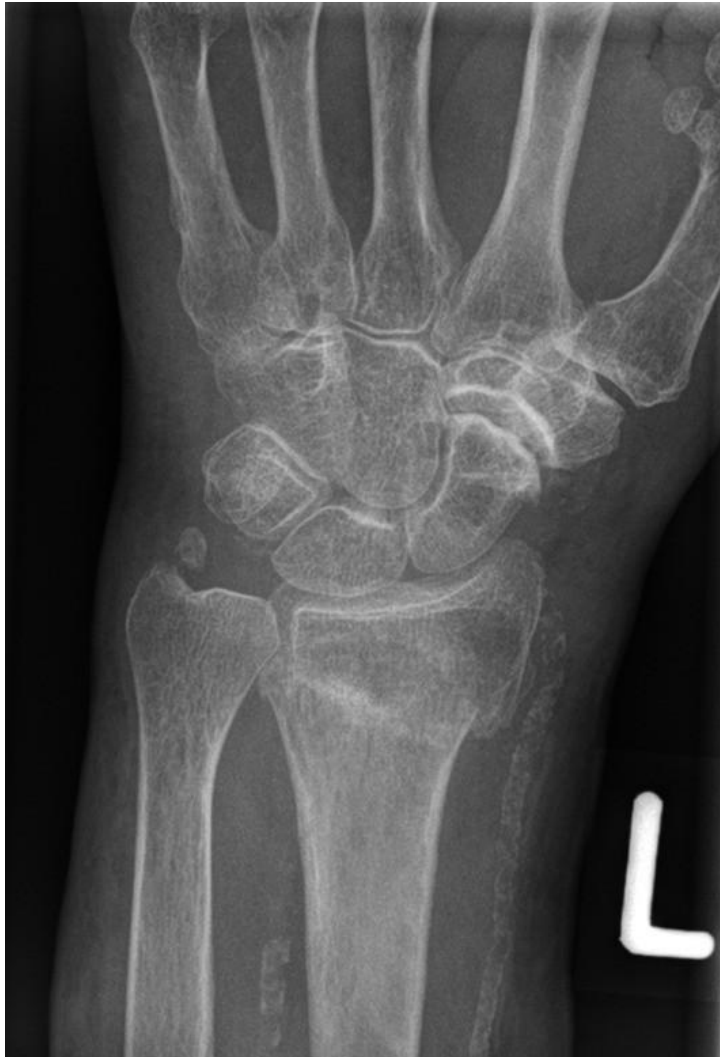

Which is the most likely diagnosis?

- A.** Distal radial fracture
- B.** Epiphyseal plate fracture
- C.** Greenstick fracture
- D.** Radial head dislocation
- E.** Scaphoid fracture



- 44.** A 72 year old man has severe pain and swelling of the right knee associated with fever and malaise. There is no history of trauma. He has a 20 year history of diabetes and hypertension.

His temperature is 38.1°C, pulse rate 105 bpm, BP 152/78 mmHg. He is unable to weight bear. The knee is warm, swollen and red. There is pain on active and passive movement.

Which is the most likely diagnosis?

- A.** Gout
- B.** Haemarthrosis
- C.** Pseudogout
- D.** Reactive arthritis
- E.** Septic arthritis



- 45.** A 20 year old man with type 1 diabetes mellitus collapses on the surgical ward. He has not eaten for 24 hours. He is receiving intravenous antibiotics and fluids for suspected appendicitis.

He is unconscious. His capillary blood glucose is 1.9 mmol/L.

Which is the most appropriate management?

- A.** 50 mL of 5% glucose intravenously
- B.** 100 mL of 20% glucose intravenously
- C.** 100 mL of orange juice orally
- D.** Buccal GlucoGel[®]
- E.** Glucagon 1 mg intramuscularly



- 46.** A 69 year old man has become jaundiced and very fatigued after receiving immunotherapy for 9 weeks for malignant melanoma metastatic to mediastinal lymph nodes and lumbar vertebrae. He takes paracetamol up to 1 gm four times daily for back pain.

His temperature is 36.1°C, pulse 82 bpm, BP 128/76 mmHg and respiratory rate is 15 breaths per minute.

He has skin marks from scratching and has jaundice. There is no organomegaly.

Investigations:

Alanine aminotransferase (ALT) 332 IU/L (10–50)

Albumin 28 g/L (35–50)

Alkaline phosphatase (ALP) 261 IU/L (25–115)

Bilirubin (total) 67 µmol/L (<21)

What is the most likely diagnosis?

- A.** Immune mediated hepatitis
- B.** Liver metastases
- C.** Paracetamol toxicity
- D.** Sepsis
- E.** Viral hepatitis



- 47.** A 56 year old man has diffuse bone pain. He has prostate cancer with bone metastases in his pelvis, femur and ribs. His pain is severe and is affecting his ability to complete activities of daily living.

His current medicines are:

Codeine phosphate 30 mg four times a day

Ibuprofen 400 mg three times a day

Macrogol 3350 with potassium chloride, sodium bicarbonate and sodium chloride (Movicol®) one sachet twice daily

Omeprazole 20 mg once daily

Paracetamol 1 g four times a day

Which is the most appropriate next step in his pain management?

- A.** Add pregabalin
- B.** Increase codeine phosphate
- C.** Stop codeine phosphate and start morphine sulfate
- D.** Stop codeine phosphate and start tramadol hydrochloride
- E.** Stop ibuprofen and start naproxen



48. A 25 year old man presents to his GP with a painful right ear 2 days after returning from his summer holiday in Spain. He feels otherwise well. His hearing is not affected.

There is erythema in the right ear canal, and he has pain when the tragus is depressed towards the ear canal. He has no fever. The GP prescribes simple analgesia.

Which is the most appropriate additional medication to prescribe?

- A.** Acetic acid ear drops
- B.** Antibiotic and steroid ear drops
- C.** Oral antibiotics
- D.** Sodium bicarbonate ear drops
- E.** Warm olive oil ear drops



49. A 27 year old woman has severe shortness of breath 1 hour postoperatively. She was admitted 6 hours earlier with isolated lower limb injuries from a motorcycle collision. She underwent surgery to stabilise lower limb fractures and received 4 units of red cells and 2 units of plasma.

Her temperature is 38.1°C, pulse rate 158 bpm, BP 108/88 mmHg, respiratory rate 28 breaths per minute and oxygen saturation 88% breathing high-flow oxygen.

Chest X-ray: bilateral pulmonary infiltrates

Which is the most likely cause for her deterioration?

- A.** Acute lung injury
- B.** Anaphylaxis
- C.** Aspiration pneumonitis
- D.** Pulmonary embolism
- E.** Sepsis



- 50.** A 16 year old girl presents to the Emergency Department after an episode of loss of consciousness following a fall. She had consumed an excessive amount of alcohol at a party before the fall.

She has a dirty scalp wound and cannot remember recent events. Her pulse rate is 68 bpm, BP 110/80 mmHg and oxygen saturation 98% breathing air. She opens her eyes to command and is confused. Her capillary blood glucose is 6.0 mmol/L.

Her wound is cleaned and sutured.

Which is the most appropriate immediate management plan?

- A.** Admit and observe for 24 h
- B.** CT scan of head
- C.** Discharge with head injury instructions
- D.** Refer to neurosurgeon
- E.** X-ray of skull



51. A 3 year old girl has an abnormal gait, toe-walking with her right foot.

When her right hip is fully flexed, there is limited abduction compared with the left hip joint.

Imaging confirms developmental dysplasia of the right hip.

What is the most appropriate management?

- A.** Observation
- B.** Pavlik harness
- C.** Physiotherapy
- D.** Sequential casting
- E.** Surgical reduction and tenotomy



- 52.** A 56 year old woman has two episodes of vaginal bleeding in 3 months. Her periods stopped 3 years ago. She does not have any postcoital bleeding, pain or discharge.

Abdominal and pelvic examination is normal, other than mild atrophic vaginitis.

Which is the most appropriate next step in management?

- A.** Arrange for abdominal ultrasonography
- B.** Refer urgently to gynaecology
- C.** Screen for sexually transmitted infections
- D.** Start hormone replacement therapy
- E.** Take a cervical smear



- 53.** A 13 year old boy develops severe left-sided testicular pain of acute onset over 3 hours, associated with lower abdominal pain and vomiting. There is no history of trauma.

His temperature is 37.8°C, pulse rate 116 bpm, BP 112/76 mmHg and oxygen saturation 99% breathing air. He has generalised lower abdominal tenderness, but no guarding. The left testis is very tender and swollen. There is no scrotal transillumination.

Which is the most appropriate next step in management?

- A.** Admit for observation
- B.** Arrange CT of pelvis
- C.** Start doxycycline and discharge
- D.** Start ibuprofen and discharge
- E.** Urgent surgical exploration



54. A 23 year old man wakes one morning distressed, with his head and neck twisted to one side. He has schizophrenia and takes risperidone.

What is the most appropriate treatment to relieve his symptoms?

- A.** Haloperidol
- B.** Levetiracetam
- C.** Lorazepam
- D.** Olanzapine
- E.** Procyclidine



55. A 45 year old man has been having palpitations, sweating, nightmares and feeling very anxious for 6 weeks. This started after he had an injury at work, and had a deep laceration to the leg from a loose piece of machinery on the factory track. The wound is now healing well, but he repeatedly thinks about the accident. He is unable to concentrate on his job quality assuring small metal parts on the factory conveyor belt, and requests medication to relieve his symptoms and allow him to continue working.

He has no other health conditions.

Which is the most appropriate response to this request?

- A.** Offer advice on sleep hygiene
- B.** Prescribe diazepam
- C.** Prescribe zopiclone
- D.** Refer for eye movement desensitising and reprocessing (EMDR)
- E.** Refer for trauma-focused cognitive behaviour therapy (CBT)



56. A 28 year old woman undergoes a diagnostic laparoscopy for chronic pelvic pain. Dark brown spots are seen in the rectouterine pouch with a dark brown cyst in the right ovary.

Which is the most likely diagnosis?

- A.** Adenomyosis
- B.** Dermoid cyst of right ovary
- C.** Endometriosis
- D.** Pelvic inflammatory disease
- E.** Polyendocrine metabolic ovarian syndrome (polycystic ovary syndrome)



57. A 34 year old woman has a thin, watery, greenish-yellow vaginal discharge. This has been associated with some itchy discomfort and dyspareunia.

Which is the most likely diagnosis?

- A.** Bacterial vaginosis
- B.** Candidiasis
- C.** Gonorrhoea
- D.** Herpes
- E.** Trichomoniasis



58. A 38 year old woman seeks advice for contraception. She has four children. Her last two pregnancies resulted from her forgetting to take her combined oral contraceptive pill. She also has troublesome heavy periods.

Which is the most appropriate contraceptive to recommend?

- A.** Copper intrauterine contraceptive device
- B.** Depot progestogen injection
- C.** Laparoscopic sterilisation
- D.** Progestogen-only intrauterine system
- E.** Progestogen-only pill



59. A 24 year old man has 3 weeks of a painful penis.

His foreskin is easily retractable. On the glans, there are multiple painful shallow ulcers that are tender to touch. He has tender palpable lymph nodes in his groin.

What is the most likely diagnosis?

- A.** Candidal balanitis
- B.** Genital herpes
- C.** Lichen sclerosus
- D.** Penile squamous carcinoma
- E.** Syphilis



60. A 32 year old woman requests a termination of pregnancy. She is 14 weeks pregnant. She states that due to her religious belief, this has been a very difficult decision for her. She states that she is not ready to have children and worries that it may worsen her depression and anxiety. Her husband does not yet know of the pregnancy but is keen to start a family.

She denies abuse in the relationship, and states that her husband is otherwise supportive and they are happy.

Which is the most appropriate action?

- A.** Inform her husband about the pregnancy
- B.** Organise the termination of pregnancy
- C.** Recommend that she returns in 1 week for further discussion
- D.** Suggest that she discusses this with her religious faith leader
- E.** Suggest that she re-attends with her husband



61. A 25 year old woman has had fresh vaginal bleeding for 2 days. The bleeding is more than just spotting, but lighter than her usual period. There have been no clots and there is no pain. She has just missed her second menstrual period; she usually has 28-day cycles. A home pregnancy test was positive last week.

Her abdomen is soft and non-tender. Her uterus is equivalent to approximately 8–9 weeks' size, the cervical os is closed and there is slight fresh vaginal bleeding.

Which is the most likely diagnosis?

- A.** Complete miscarriage
- B.** Incomplete miscarriage
- C.** Inevitable miscarriage
- D.** Missed miscarriage
- E.** Threatened miscarriage



62. A two year old boy has a fever and a rash. He attends a nursery and had a chickenpox contact 5 days ago. For 2 days he has had a fever, been miserable and had a runny nose. One day ago, he developed a pink rash that has moved from his face down to his trunk. His family refused all childhood vaccinations.

He has several white spots in his mouth and conjunctivitis. He has a pink rash that is made up of clusters of pink lesions that are raised, 2–5 mm in diameter and blanch under pressure. The rash is over his face and his trunk.

Which is the most likely diagnosis?

- A.** Diphtheria
- B.** Kawasaki disease
- C.** Measles
- D.** Rubella
- E.** Varicella



- 63.** A 31 year old woman and her 34 year old husband have 3 years of primary subfertility. The woman has an irregular menstrual cycle and states that she menstruates every 32–35 days. Otherwise, she has no significant medical history. Her husband is fit and well, and semen analysis demonstrates no abnormalities.

Which is the most appropriate investigation?

- A.** Early follicular phase luteinising hormone and FSH
- B.** Early follicular phase oestradiol
- C.** Early follicular phase progesterone
- D.** Mid luteal phase oestradiol
- E.** Mid luteal phase progesterone



- 64.** A 40 year old woman has a hysterectomy and bilateral salpingo-oophorectomy for endometriosis. The procedure is uneventful, and she is recovering well.

Which treatment should be started before discharge?

- A.** Continuous combined HRT
- B.** Cyclical combined HRT
- C.** Oestrogen only HRT
- D.** Oestrogen and testosterone HRT
- E.** Progestogen and testosterone HRT



65. A 39 year old woman at 37 weeks' gestation visits her GP, worried about reduced fetal movements for 24 hours. She feels extremely tired. This is the second time in this pregnancy that she has presented with these symptoms. She has previously delivered a baby at 39 weeks with a birth weight of 2 kg.

She has a symphysis-fundal height of 36 cm. The fetal heart rate is 127 bpm. Urinalysis is normal.

Which is the most appropriate next step in management?

- A.** Refer to community midwife
- B.** Refer to the maternity assessment unit
- C.** Request a full blood count
- D.** Request outpatient ultrasonography
- E.** Review in 1 week



- 66.** A 2 year old boy has developed a dry barking cough after 3 days of being coryzal. He has not been feeding properly and has become progressively more distressed.

His temperature is 38.0°C, heart rate 135 bpm (95–140) and respiratory rate 35 breaths per minute (25–30). He is moderately dehydrated. There is a coarse, high-pitched noise on inspiration.

Which is the most appropriate treatment?

- A.** Nebulised adrenaline/epinephrine
- B.** Nebulised ribavirin
- C.** Nebulised salbutamol
- D.** Oral amoxicillin
- E.** Oral dexamethasone



- 67.** A 7 year old girl presents to her GP with bedwetting for the past 2 weeks. She is slightly sore when passing urine and has occasionally wet herself during the day. Her mother also reports that she started at a new school 6 weeks ago and is finding it difficult to adjust to the new class.

Physical examination is normal.

Which is the most appropriate next step?

- A.** Recommend bell and pad alarm
- B.** Refer for psychological support
- C.** Refer to paediatrician
- D.** Restrict daily intake of fluid
- E.** Urinalysis



- 68.** A 5 year old boy attends the Emergency Department with 2 days of fever and cough. He is eating and drinking normally. He has no allergies.

His temperature is 37.4°C, pulse rate 110 bpm (80–120), respiratory rate 22 breaths per minute (20–25) and oxygen saturation 99% breathing air. He has no respiratory distress, but coarse crepitations are audible in the right upper zone, with good air entry throughout both lung fields.

Which is the most appropriate antibiotic treatment?

- A.** IV co-amoxiclav
- B.** IV piperacillin–tazobactam
- C.** No antibiotic
- D.** Oral amoxicillin
- E.** Oral doxycycline



69. A newborn baby boy has worsening grunting at 90 minutes of age. The midwives report that this started 30 minutes ago. He was born by elective caesarean section at 38 weeks gestation and weighed 3.5 kg. There was prolonged rupture of membranes for 32 hours. Maternal vaginal swabs were negative during pregnancy.

His temperature is 37.9°C (36.0–37.9), heart rate 155 bpm (110–150), respiratory rate 55 breaths per minute (30–50) and oxygen saturation 91% breathing air.

Investigations:

Capillary blood gas breathing air

pH 7.24 (7.35–7.45)

PCO₂ 9.6 kPa (4.6–6.4)

Bicarbonate 23 mmol/L (22–30)

Which is the most appropriate immediate management?

- A.** Chest X-ray
- B.** Continuous positive airway pressure
- C.** Exchange transfusion
- D.** Intravenous antibiotics
- E.** Lumbar puncture



70. A three year old boy has been waking up screaming at night for 3 months. He makes sounds, but does not vocalise any words and does not respond to his name. He started walking at 14 months, and walks and runs on his tip toes. He is not potty trained and still wears nappies. He is unable to help with dressing and putting shoes and socks on. He started having tantrums a year ago and these have become more frequent, almost daily.

Which is the most likely diagnosis?

- A.** Attention deficit hyperactivity disorder
- B.** Autism spectrum disorder
- C.** Global developmental delay
- D.** Neglect
- E.** Sensorineural hearing loss



- 71.** A 7 month old boy has vomiting for the past 6 hours and is unable to keep feeds down. He has had episodes of pallor while flexing his knees into his chest. He started weaning 1 month ago and tried cucumber for the first time today.

His temperature is 36.8°C, pulse rate 144 bpm, BP 80/54 mmHg, respiratory rate 36 breaths per minute (30–40) and oxygen saturation 99% breathing air. He looks pale and lethargic but is alert.

Capillary blood gas:
pH 7.39 (7.35–7.45)
PCO₂ 5.3 kPa (4.6–6.4)
Bicarbonate 23 mmol/L (22–30)

Lactate 5.6 mmol/L (1–2)

Urinalysis: negative

Which is the most appropriate diagnostic investigation?

- A.** Electroencephalography
- B.** Specific IgE
- C.** Stool virology
- D.** Ultrasonography of abdomen
- E.** Urine microscopy and culture



- 72.** A 35 year old woman is feeling anxious and irritable with poor concentration and a sense of feeling detached. She was attacked 5 days ago on her way home from work. She keeps thinking about the attack and her sleep is poor. She is still able to enjoy socialising and has been attending work as normal.

What is the most likely diagnosis?

- A.** Acute stress reaction
- B.** Adjustment disorder
- C.** Generalised anxiety disorder
- D.** Panic disorder
- E.** PTSD



73. A 23 year old man has 1 month of episodes of blurred vision. These occur when he is revising for exams. During these episodes, his vision becomes blurry, he has a throbbing headache, his heart races and he feels really worried that he might die. The symptoms settle within 15 minutes, but he then worries about the time that this is wasting. He has had six episodes.

Physical examination is normal.

Which is the most likely cause of his presentation?

- A.** Cardiac arrhythmia
- B.** Complex partial seizures
- C.** Panic disorder
- D.** Social phobia
- E.** Somatisation



74. A 72 year old man has a fractured neck of femur following a fall at home. He has been drinking one 70cl bottle of whisky per day for at least the last 5 years. He has not had an alcoholic drink in the last 24 hours. His BMI is 17 kg/m². He is prescribed analgesia and vitamin supplementation.

Which is the most appropriate additional medication to prescribe?

- A.** Chlordiazepoxide
- B.** Gabapentin
- C.** Haloperidol
- D.** Lamotrigine
- E.** Mirtazapine



- 75.** A 28 year old woman has end-stage renal disease and requires haemodialysis. She refuses treatment because she has an intense fear of needles. She feels highly anxious, experiences palpitations and shortness of breath, and faints at the sight of a needle. She has previously avoided vaccinations and blood tests.

Which is the best treatment for her psychological condition?

- A.** Cognitive therapy
- B.** Diazepam
- C.** Fluoxetine
- D.** Mindfulness
- E.** Systematic desensitisation



- 76.** A 32 year old man has repetitive and unpleasant thoughts that are making him unhappy and anxious. He recognises that these are his own, but is unable to ignore them.

Which is the most likely diagnosis?

- A.** Anankastic personality disorder
- B.** Delusional disorder
- C.** Generalised anxiety disorder
- D.** Mixed anxiety and depressive disorder
- E.** Obsessive compulsive disorder



- 77.** All of the residents over 40 years of age living in a small town had their risk factors for dementia (e.g. cholesterol, BP, smoking status) measured and have been followed up for more than 20 years to look at outcomes (e.g. cognitive impairment, independent living).

Which type of study does this describe?

- A.** Case–control study
- B.** Ecological study
- C.** Prospective cohort study
- D.** Qualitative study
- E.** Retrospective cohort study



- 78.** A 55 year old man is brought to the Emergency Department with a generalised convulsion. He was treated for bowel cancer with liver metastases 6 months earlier. He is given analgesia.

MR scan of brain shows four metastases in his right cerebral cortex, with surrounding cerebral oedema and midline shift. He is treated with dexamethasone, levetiracetam and omeprazole.

Which is the most appropriate advice regarding driving?

- A.** He should not drive until established on anti-seizure medication
- B.** He should not drive until he has completed definitive therapy
- C.** He should not drive until permitted by the Driver and Vehicle Licensing Agency
- D.** He will not be permitted to drive again
- E.** There is no restriction on driving



79. A 28 year old woman who is 20 weeks pregnant (G1P0) attends the GP surgery with increased swelling, tightness and redness of her left leg from the groin to the foot.

Her left leg is swollen compared with the right. It feels warmer and there is erythema. Compression ultrasonography confirms an iliofemoral DVT.

Which is the most appropriate management?

- A.** Direct oral anticoagulant (apixaban)
- B.** Low molecular weight heparin (tinzaparin sodium)
- C.** Platelet aggregation inhibitor (ticagrelor)
- D.** Unfractionated heparin
- E.** Vitamin K antagonist (warfarin sodium)



80. A 28 year old woman has her first cervical smear. The cervix looks normal on speculum examination. The report states that she has high-grade dyskaryosis.

Which is the most appropriate course of action?

- A.** Cervical cone biopsy
- B.** Colposcopy
- C.** Human papilloma virus testing
- D.** Repeat smear in 3 months
- E.** Ultrasound scan of pelvis



- 81.** A 24 year old woman has severe right-sided abdominal pain of sudden onset. She is 32 weeks pregnant. Her first child was delivered by lower-segment Caesarean section. She has no vaginal loss.

Her temperature is 37.2°C, pulse rate 100 bpm and BP 105/65 mmHg. On palpation, the uterus is tender. Urinalysis is negative.

Which is the most likely cause of her presentation?

- A.** Appendicitis
- B.** Chorioamnionitis
- C.** Placenta praevia
- D.** Placental abruption
- E.** Uterine rupture



82. A 40 year woman, currently 36 weeks into her second pregnancy, attends the antenatal clinic to discuss her options for mode of delivery. She has gestational diabetes and placenta praevia. In her first pregnancy, she was delivered by a caesarean section. Her BMI is 35 kg/m².

Which of her risk factors is the strongest contra-indication to a vaginal delivery?

- A. BMI
- B. Gestational diabetes
- C. Maternal age
- D. Placenta praevia
- E. Previous caesarean section



83. A 25 year old man has 1 week of urethral discharge and dysuria. He takes no regular medication. He has no regular partner.

Chlamydia is suspected.

Which is the most appropriate next step?

- A.** Azithromycin
- B.** Doxycycline
- C.** First-catch urine
- D.** Serum chlamydial antibodies
- E.** Urethral swab



84. A 6 week old boy presents to the Emergency Department with vomiting large amounts of milk after every feed. A small, round mass is palpable in the epigastrium. A venous blood gas sample is taken for analysis.

Which blood gas result would be characteristic of the most likely diagnosis?

- A.** Hyperchloraemic hyperkalaemic metabolic acidosis
- B.** Hyperchloraemic hypokalaemia respiratory acidosis
- C.** Hypochloraemic hyperkalaemic metabolic acidosis
- D.** Hypochloraemic hypokalaemic metabolic alkalosis
- E.** Hypochloraemia hypokalaemic respiratory alkalosis



85. A 62 year old woman has been feeling unwell for 24 hours. She has a history of depression and her medication was changed from sertraline to venlafaxine 2 days ago.

She is sweaty. Her temperature is 37.8°C, pulse rate 116 bpm and BP 175/92 mmHg. She has confusion, agitation and very brisk reflexes.

Which is the most likely diagnosis?

- A.** Acute dystonic reaction
- B.** Hyponatraemia
- C.** Neuroleptic malignant syndrome
- D.** Serotonin syndrome
- E.** Tardive dyskinesia



86. A three year old boy has an unsteady gait. He was born by forceps delivery. He has had delay in reaching his gross motor developmental milestones.

He is clumsy, un-coordinated and has a tendency to stagger when walking.

Which part of the brain is most likely to have been damaged?

- A.** Brain stem
- B.** Cerebellum
- C.** Frontal lobes
- D.** Occipital lobes
- E.** Sensory cortex



87. A 10 year old boy injures his left arm when he falls off a trampoline. He is exquisitely tender over the midshaft of the ulna, where there is associated swelling.

Investigations:

X-ray left forearm: Displaced fracture of the midshaft of the left ulna.

Which is the most likely associated injury?

- A.** Distal radio-ulnar joint disruption
- B.** Distal radius fracture
- C.** Olecranon fracture
- D.** Radial head dislocation
- E.** Ulnar styloid fracture



- 88.** A 35 year old man has schizophrenia. He attends the Emergency Department in distress because voices are telling him to harm his parents. He describes two voices, one male and one female, which talk directly to him and command him to do things which he actively tries to resist.

Which term best describes what he is hearing?

- A.** Pseudo-hallucinations
- B.** Second person auditory hallucinations
- C.** Third person auditory hallucinations
- D.** Thought echo
- E.** Thought insertion



- 89.** A 12 year old girl cannot stand on her right leg because of pain in the hip. She grazed her thigh playing football 6 days ago, and for the past 48 hours has been having intermittent fevers.

Her temperature is 38.4° C, pulse rate 110 bpm.

Investigations:

White cell count $24.5 \times 10^9/L$ (3.8–10.0)

Neutrophils $20.5 \times 10^9/L$ (2.0–7.5)

CRP 106 mg/L (<5)

Hip X-ray: early periosteal reaction in the proximal femur. There is no fracture or joint effusion.

Which is the most likely diagnosis?

- A.** Osteomyelitis
- B.** Perthes' disease
- C.** Septic arthritis
- D.** Slipped upper femoral epiphysis
- E.** Transient synovitis



90. A 6 week old baby has poor feeding. She is bottle fed every 4–5 hours. Recently, she has been struggling to finish her feed. Her parents report that she seems more tired, sweaty and breathless during feeding. She has had poor weight gain over the past 3 weeks. She was born at term, and the pregnancy and antenatal scans were normal.

Her temperature is 36.8°C, heart rate Pulse 160 bpm (110–150), respiratory rate 60 breaths per minute (30–50) and oxygen saturation 96% in air. She has a pansystolic murmur over her left sternal edge, radiating over the praecordium.

Which is the most likely diagnosis?

- A.** Coarctation of the aorta
- B.** Patent ductus arteriosus
- C.** Patent foramen ovale
- D.** Pulmonary stenosis
- E.** Ventricular septal defect



- 91.** A 20 year old man had a 2 week episode when he believed his neighbours in the flat above him were trying to kill him by pumping poisonous gas into his flat. He remembered that he could smell the gas, but no one else had noticed any such smell. He also reported being able to hear his neighbour's voice repeatedly taunting him. He has no previous mental health issues and denies any illicit substance use. His symptoms have now resolved.

Which is the most likely diagnosis?

- A.** Acute and transient psychotic episode
- B.** Delusional disorder
- C.** Manic episode
- D.** Paranoid schizophrenia
- E.** Schizotypal disorder



- 92.** A 69 year old woman becomes aggressive 2 days after being admitted to hospital with a fractured femur. She thinks that she is in a prison and can hear voices of prison guards talking to each other about how they want to hurt her. Her symptoms are worse at night and she sleeps mostly during the day. Her mood is labile: at times sad and tearful, at times angry and aggressive. On admission, she was calm with no apparent psychiatric symptoms and was cognitively intact. She has no history of psychiatric problems. She refuses to be examined.

Which is the most likely diagnosis?

- A.** Bipolar disorder
- B.** Delirium
- C.** Dementia
- D.** Depressive episode with psychotic symptoms
- E.** Paranoid schizophrenia



- 93.** A 13 month old boy unexpectedly banged his head. Shortly afterwards, he fell to the ground and became pale and floppy. His eyes rolled back. His mother picked him up and blew on his face. He recovered within 1 minute but was miserable for half an hour after this episode. He is now bright, alert and playing happily. He has no other history of note and is developing normally.

His temperature is 37.3°C, pulse rate 130 bpm (110-160), BP 88/40 mmHg (85-95/40-50), respiratory rate 32 breaths per minute (20-40) and oxygen saturation 99% breathing air. Cardiovascular and neurological examination are normal.

Which is the most likely diagnosis?

- A.** Febrile seizure
- B.** Hypertrophic obstructive cardiomyopathy
- C.** Reflex anoxic seizure
- D.** Supraventricular tachycardia
- E.** Tonic seizure



94. A 22 year old man is admitted by ambulance after collapsing in a lecture theatre. He lives in a student hall of residence but has spent the past 3 days at his girlfriend's shared flat. He has two younger brothers aged 5 and 10 years.

He has fever, headache, confusion and a non-blanching rash. A blood culture sample grows *Neisseria meningitidis*.

Who should receive antibiotic prophylaxis?

- A.** All of the residents of his girlfriend's flat
- B.** All of the students in his hall of residence
- C.** All of the students in the lecture theatre
- D.** His girlfriend only
- E.** The ambulance crew



95. A 47 year old man is brought to the Emergency Department following a seizure.

His temperature is 37.6°C, pulse rate 92 bpm, BP 124/86 mmHg, respiratory rate 18 breaths per minute and oxygen saturation 97% breathing air. His GCS score is 14 (E4 V4 M6). He is too agitated for a full neurological examination but appears to be moving all four limbs.

Investigations:

CT scan of head: hypodensity in the left temporal lobe

He attempts to leave the department, stating that he needs to pick up his children. The doctor is unable to persuade him to stay.

Which is the most appropriate next step?

- A.** Alert the adult safeguarding/social services team
- B.** Allow him to leave after completing a self-discharge form
- C.** Complete a capacity assessment
- D.** Refer to psychiatry
- E.** Sedate him with intramuscular haloperidol



- 96.** A 23 year old man has painful ulcers on his genitals for 1 week (see image). The lesions became pustular and spread to his torso, arms and legs. He had unprotected sexual intercourse with a new male partner 2 weeks ago.



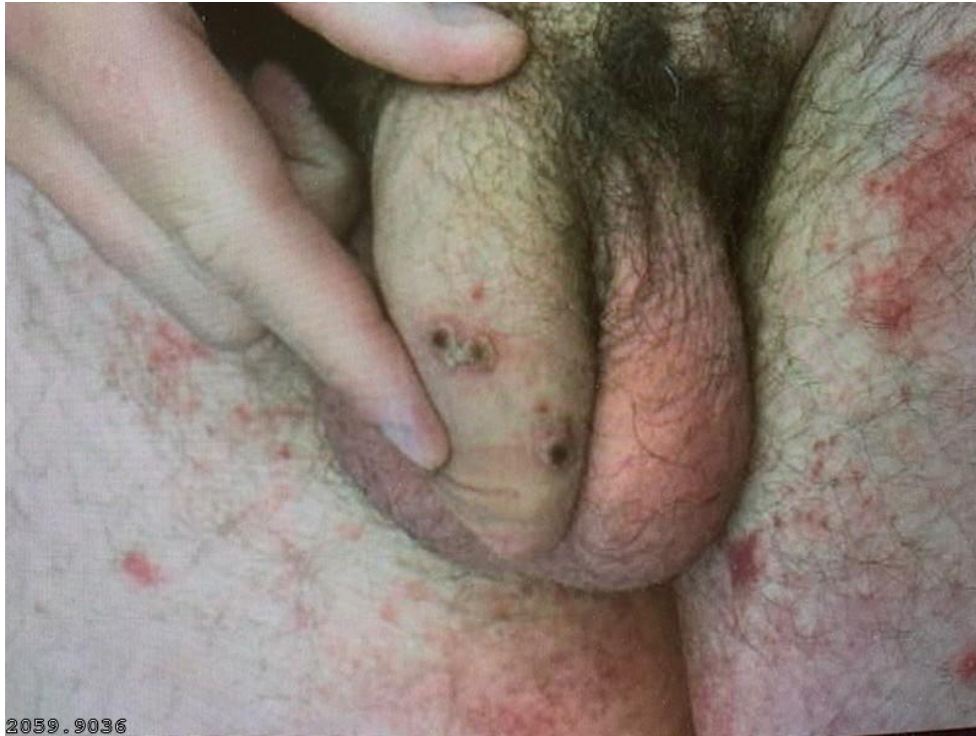

What is the most likely organism?

- A.** Herpes simplex
- B.** Mpox (Monkeypox) virus
- C.** *Neisseria gonorrhoeae*
- D.** *Treponema pallidum*
- E.** Varicella zoster



97. A 22 year old woman presents to the Emergency Department after a paracetamol overdose. She has had multiple suicide attempts since the age of 14 years. The trigger in this case was a break-up with her boyfriend. She reports that she has daily mood swings from depression to intense anger, to feeling extremely happy. She often cuts her wrists to alleviate dysphoria. When under stress, she experiences feelings of unreality, sometimes hearing a voice telling her to kill herself.

Which is the most likely diagnosis?

- A.** Bipolar affective disorder
- B.** Illicit substance abuse
- C.** Personality disorder
- D.** Recurrent depressive episodes
- E.** Schizophrenia



- 98.** In a clinical trial to lower cardiovascular risk following myocardial infarction, patients are randomised either to receive usual care plus a new drug (Group A) or usual care only (Group B). At the beginning of the study, there are 100 patients in each group. After 5 years, 15/100 patients in Group A have died and 20/100 patients in Group B have died.

Which is the number of patients who must be treated for 5 years with the new drug to prevent one death?

- A.** 4
- B.** 5
- C.** 10
- D.** 20
- E.** 50



- 99.** A 19 year old man has been feeling paranoid for 1 week. He reports that he can hear a male voice telling him to hurt himself and making derogatory comments to him. Following initiation of an antipsychotic medication (olanzapine), his symptoms completely resolve within 2 weeks.

Which is the most likely diagnosis?

- A.** Acute and transient psychotic disorder
- B.** Delusional disorder
- C.** Paranoid schizophrenia
- D.** Schizoaffective disorder
- E.** Schizophreniform disorder



100. A 27 year old woman is referred to the gynaecology clinic with repeated postcoital bleeding. She is taking the combined oral contraceptive pill and has regular bleeds with no intermenstrual bleeding or other symptoms. She is up to date with her cervical smears.

Which is the most likely cause of her bleeding?

- A. Cervical atrophy
- B. Cervical cancer
- C. Cervical ectropion
- D. Cervical polyp
- E. Chlamydial infection